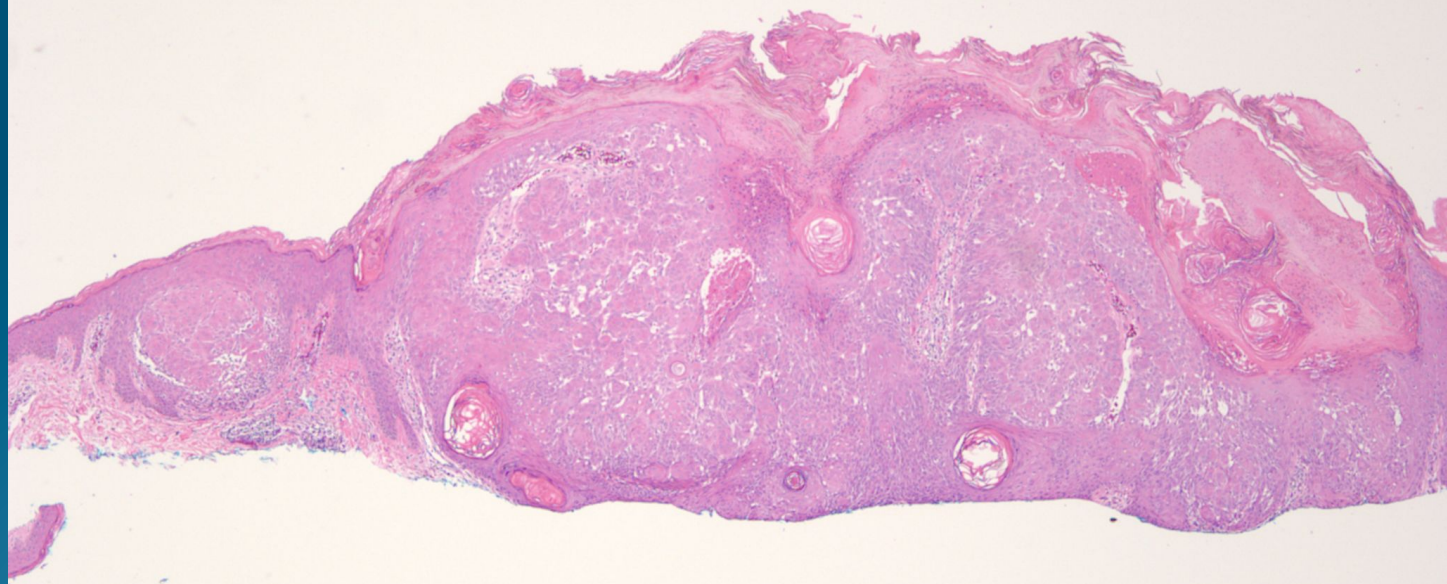
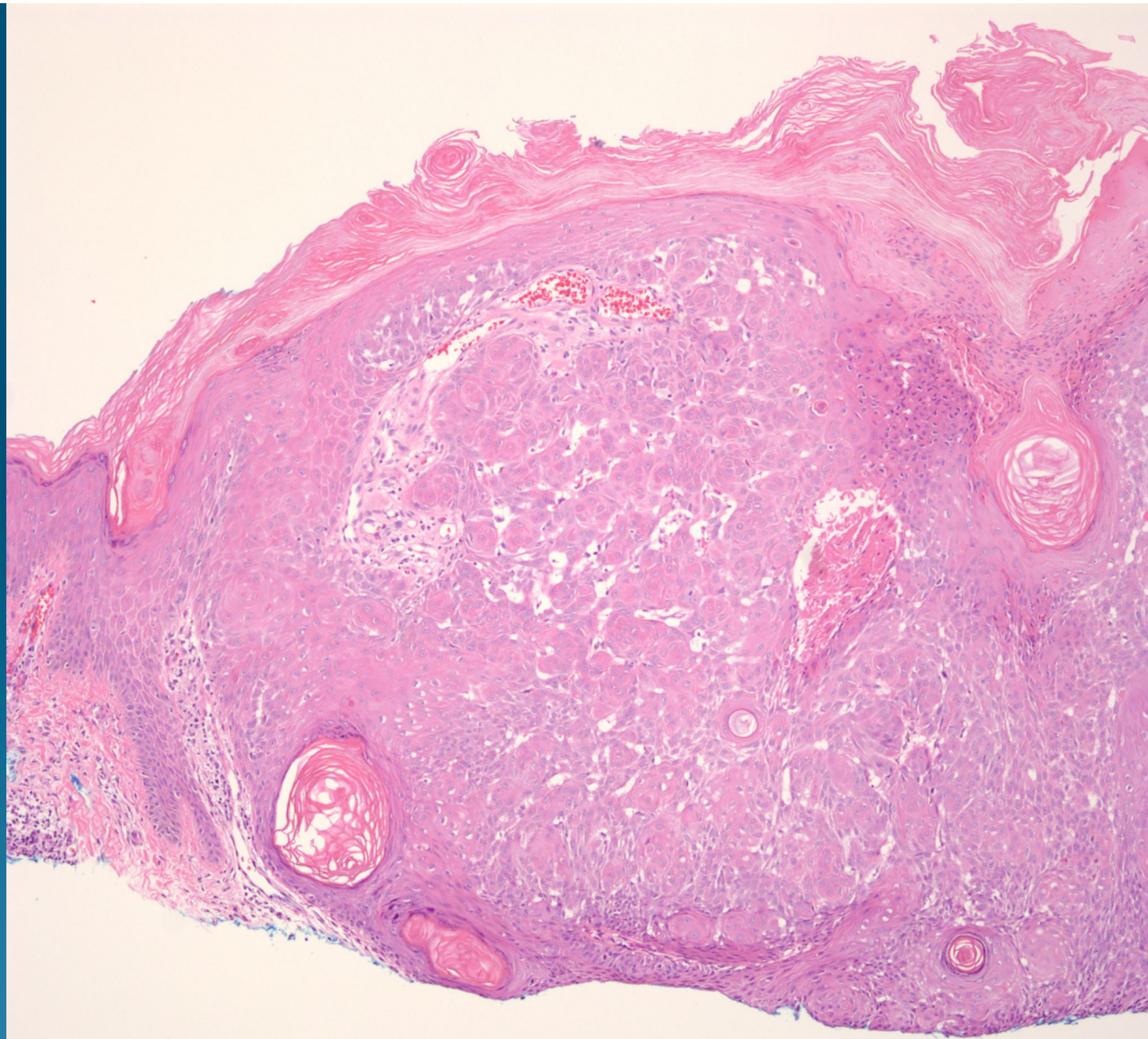
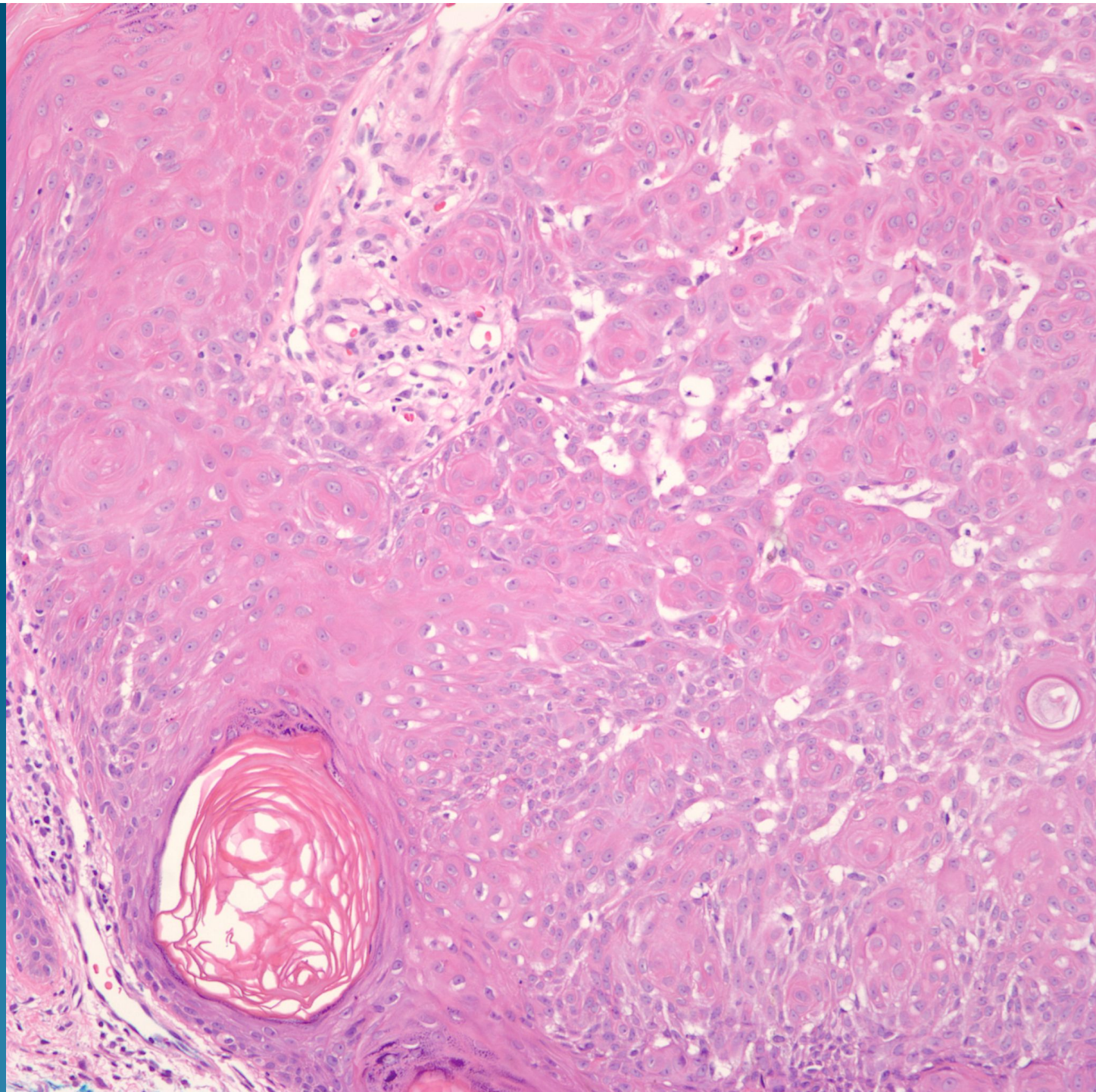
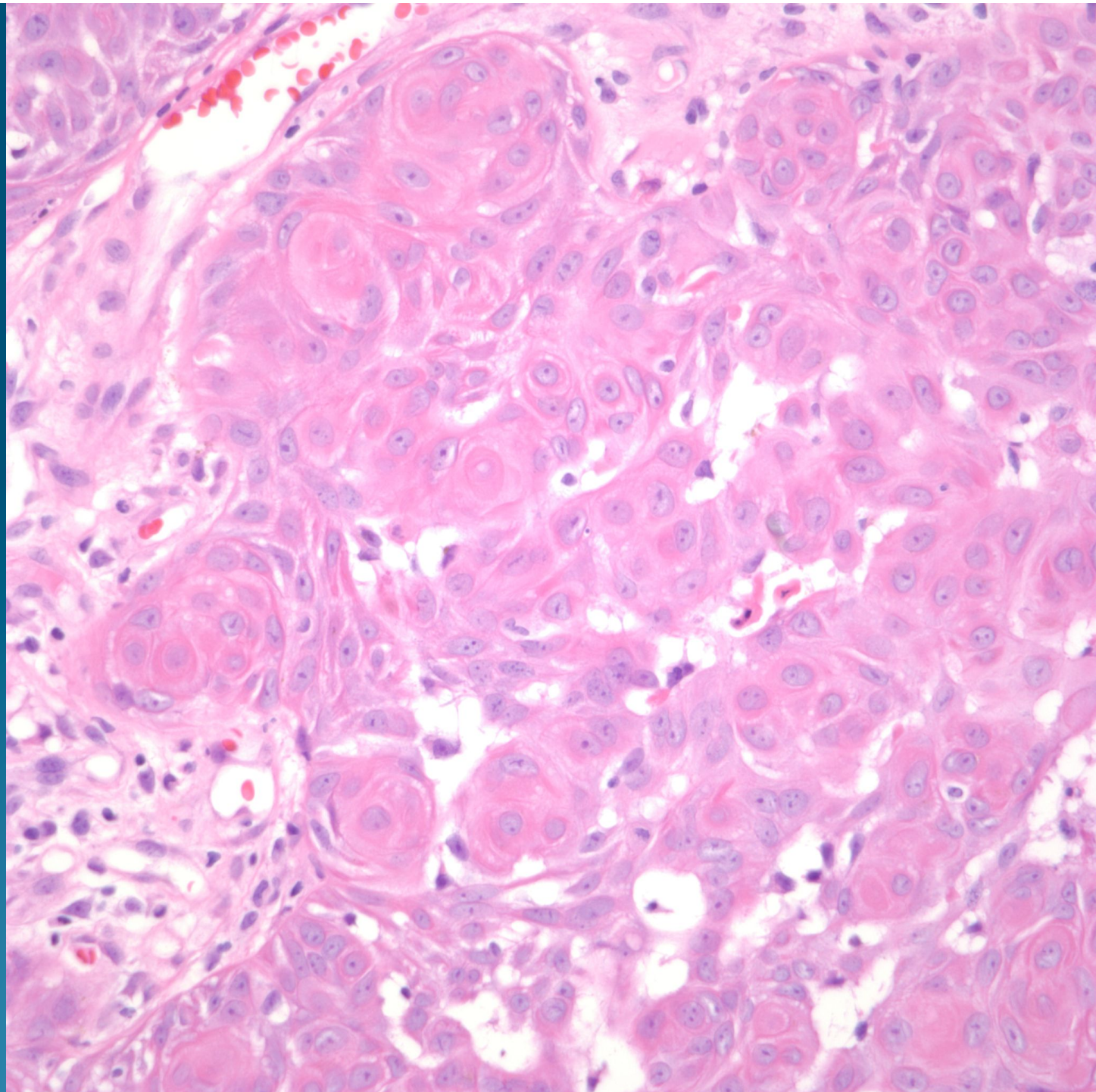








What is the best diagnosis?

- A. Bowen's disease
- B. Hidroacanthoma simplex
- C. Irritated Seborrheic Keratosis
- D. Eccrine Poroma
- E. Trichilemmoma

Irritated Seborrheic Keratosis

Pearls



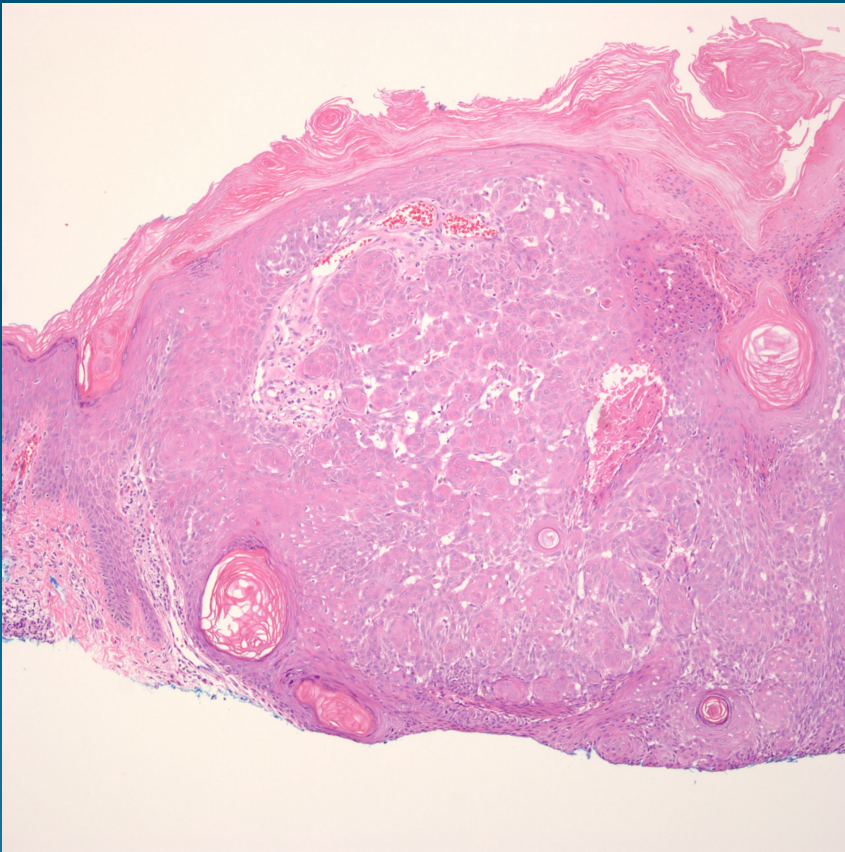

- Silhouette of typical seborrheic keratosis
- Numerous squamous eddies with bland cytologic features
- May have focal acantholytic features